Primary cutaneous mucoepidermoid carcinoma infiltrating the parotid gland

A. MINNI, R. ROUKOS, A. DE CARLO, G. DI TILLO, G. ILLUMINATI¹, P. GALLO²

Department of Sensory Organs, ¹Department of Surgery Francesco Durante, ²Department of Pathology; Sapienza University of Rome, Rome, Italy

Abstract. – Mucoepidermoid carcinoma (MEC) of the skin is an extremely rare neoplasm but is common in the major and minor salivary glands accounting of approximately 30% of all malignant tumors arising from these glands. Cutaneous involvement should be carefully assessed to exclude the possibility of metastases from distant sites. We report an 81 year-old man presenting a primary cutaneous mucoepidermoid carcinoma infiltrating his left parotid gland. Excision of the affected skin and a total parotidectomy with supraomohyoid neck dissection (level I-III) was performed followed by radiotherapy. No relapse after 2 years follow up has been observed.

Since the primary cutaneous mucoepidermoid carcinoma is an aggressive neoplasm that frequently develops metastases it is important to distinguish it from primary MEC originating from the salivary glands for better management and suitable therapeutic decisions.

Key Words:

Mucoepidermoid carcinoma, Parotid neoplasms, Skin neoplasms.

Introduction

Mucoepidermoid carcinoma (MEC) is a relatively common neoplasm. Primary MEC accounts for approximately 30% of all malignant tumors arising in major and minor salivary glands^{1,2}. Most commonly affects the salivary glands, especially the parotid but also submandibular, and minor salivary glands. In the lacrimal gland the incidence is approximately 1.5-4 $\%^{3,4}$. It may rarely be reported in the esophagus, lung, bronchi and trachea, also in the breast, thymus, thyroid, pancreas and female genital tract⁵⁻¹². Cutaneous involvement as a primary origin is extremely rare with only 11 cases reported in the medical literature¹³⁻²³. Thus, in cases when the skin is affected it is important to rule out the possibility of metastases from a distant site. Several authors have advocated the use of p63, a member of the p53 gene family, to differentiate between primary epidermal or adnexal neoplasms from metastatic tumors^{24,25}.

MEC is often used synonymously with adenosquamous carcinoma (ASC)²⁶ but ASC and its clinical behavior is quite different from MEC²⁷⁻³⁰, especially in the case of a low-grade MEC, whether in the salivary gland or the skin^{31,32}. MEC is usually a low-grade neoplasm with limited metastatic potential, whereas adenosquamous carcinoma (ASC) is a highgrade neoplasm prone to local recurrence and metastatic dissemination.

Case Report

We report an 81 year-old man presenting with a primary cutaneous mucoepidermoid carcinoma over his left cheek. He noticed a progressively growing persistent ulcerated skin lesion. Physical examination showed an erythematous, well defined, ulcerated nodule on his left cheek. No systemic symptoms have been found while only lateral-cervical adenopathy was present.

Echotomography, fine needle aspiration and head-neck MRI have been performed and showed a lesion infiltrating the parotid and extending to the parapharyngeal and paravertebral spaces (Figure 1).

Metastasis from another primary origin different from skin was ruled out by a complete physical examination, blood test and a total body PET CT scan.

The affected skin was excised and total parotidectomy with supraomohyoid neck dissection (level I-III) have been performed followed by radiotherapy. The patient was disease-free after two years follow-up.

The sample showed a grey-brownish fragment that measured cm 1.2×0.5 with cystic and mucoid aspects (Figure 2). The histologic exam, in Haematoxylin Eosin staining, demonstrated a cystic formation full of mucoid material and fibrotic connective tissue with focal chronic in-

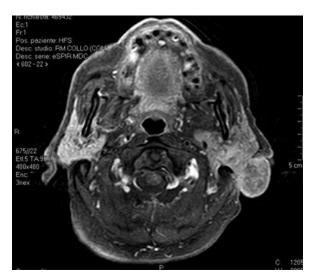

Figure 1. A voluminous cutaneous lesion of about 7 cm that infiltrates the left parotid, involving the superficial and deep lobes. It extends to the parapharyngeal and paravertebral spaces reaching the apex of the mastoid and the styloid process. Lymph nodes of about 1.5 cm are present in the left laterocervical, jugulo-digastric and submandibular sites.

flammatory infiltration. It is delimited by an epithelium constituted of a mixture of mucous cells, cuboidal intermediate cells and epidermoid cells; sometimes it formed papillary structures. In the pericystic connective tissue small nests of epithelium characterized by mucipar glands and a solid mass of stratified cells were found (Figure 3). The histology of the neck dissection showed metastases to two lateral-cervical lymph nodes at levels I and II. Immunohistochemistry resulted positive for cytokeratin 5/6/7, anti-human epithelial membrane antigen (EMA) and P63 and was negative for cytokeratin 20, S100 and MelanA. The neoplasm was graded as an in-

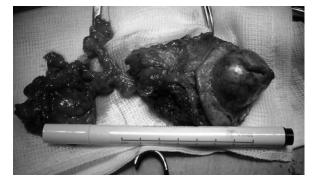

Figure 2. Macroscopic aspect of an excised primary cutaneous mucoepidermoid carcinoma. Note the 7 cm deep infiltration of the lesion.

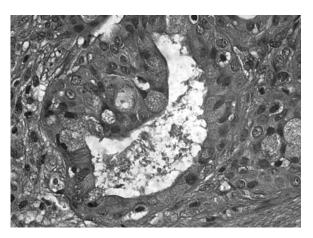

Figure 3. A 40 × Haematoxylin Eosin staining of mucoepidermoid carcinoma of the skin.

termediate (grade II) mucoepidermoid carcinoma. Since the histological pattern was suggestive that it originated from sweat glands, absent in salivary glands, together with the positive p63 staining we concluded that the appropriate diagnosis is that of a primary cutaneous mucoepidermoid carcinoma infiltrating the parotid gland hence excluding a primary neoplasm of the parotid infiltrating the skin.

Discussion

Mucoepidermoid carcinoma was established as a unique entity in 1945 by Stewart et al^{33,39} when they reported a series of 45 salivary gland tumors. It is characterized by mixtures of mucous-secreting cells, epidermoid cells, and intermediate basaloid cells in various patterns³⁴. Early attempts to distinguish between benign and malignant variants have been abandoned, with all variants currently treated as malignant³⁵. Histologic classification most often divides them into low-grade (well-differentiated) and high-grade (poorly differentiated) subtypes, although an intermediate grade has also been proposed. Also three groups have been described based on the proportion of mucin-secreting, squamous, intermediate, and clear cells and the degree of maturation of these cells. Immunohistochemical studies are positive for CK7, PanCK, EMA, and carcinoembryonic antigen while they result negative for CK20 and anti-human gross cystic disease fluid protein³⁶. Rare cases of cutaneous metastasis of MEC originating from different sites like for example bronchial origin should be taken into

account³⁷. For this reason a careful evaluation of patients to look for occult neoplasms in distant sites needs to be done. It is recommended to perform blood chemistry profile, CBC together with diagnostic imaging like total body PET CT scan and P63 immunostaining.

While more than 50% of primary cutaneous MEC would develop distant metastasis³⁷, only 2%, 16%, and 35% of low-, intermediate, and highgrade tumors from salivary glands respectively have been reported to develop metastasis²⁶. Considering the more aggressive behavior of primary cutaneous MEC, many authors consider it to be an adenosquamous carcinoma and thus consider it as a distinct and more aggressive entity to avoid confusion with the less aggressive high grade mucoepidermoid carcinoma of the major salivary glands. Although some Authors emphasize that primary mucoepidermoid carcinoma of the skin should be considered as a different entity from adenosquamous carcinoma and stress that the first is less aggressive than the latter^{19,38,39}.

Conclusions

The diagnosis of MEC is based on many findings from histopathology, immunohistochemistry and clinical features. Each of these findings is essential for an accurate diagnosis. Considering the aggressive behavior of the cutaneous MEC/ASC it is mandatory to perform the required exams to distinguish this entity from the less aggressive MEC originating from the salivary glands or other distant primary sites to avoid relapses and to decide the most suitable therapy for each entity.

References

- ELLIS GL, AUCLAIR PL. Tumors of the Salivary Gland, 3rd series. Washington, DC: Armed Forces Institute of Pathology 1996; pp. 155-176.
- GRAY MJ, HENDRIX RC, FRENCH AJ. Mucoepidermoid tumors of salivary glands. Cancer 963; 16: 183-194.
- FONT RL, GAMEL JW. Epithelial tumors of the lacrimal gland: an analysis of 265 cases. In: Jakobiec RA, ed. Ocular and adnexal tumors. Birmingham, AL: Aesculapius Publishing 1978; pp. 787-805.
- REESE AB. The treatment of expanding lesions of the orbit with particular regard to those arising in the lacrimal gland. Am J Ophthalmol 1956; 41: 3-11.
- BALOCH ZW, SOLOMON AC, LIVOLSI VA. Primary mucoepidermoid carcinoma and sclerosing mucoepidermoid carcinoma with eosinophils of the thyroid

gland: a report of nine cases. Mod Pathol 2000; 13: 802-807.

- KIM TS, LEE KS, HAN J, IM JG, SEO JB, KIM JS, KIM HY, HAN SW. Mucoepidermoid carcinoma of the tracheobronchial tree: radiographic and CT findings in 12 patients. Radiology 1999; 212: 643-648.
- PIA-FOSCHINI M, REIS-FILHO JS, EUSEBI V, LAKHANI SR. Salivary gland-like tumours of the breast: Surgical and molecular pathology. J Clin Pathol 2003; 56: 497-506.
- SIMPSON RJ, HOANG KG, HYAMS VJ, JARCHOW RC. Mucoepidermoid carcinoma of the maxillary sinus. Otolaryngol Head Neck Surg 1988; 99: 419-423.
- The World Health Organization histological typing of lung tumors. Am] Clio Pathol 1982; 77: 123-136.
- GERUGBTY RM, HENNIGAR GR, BROWN RM. Adenosquamous carcinoma of rhe nasal and laryngeal cavities. Cancer 1968; 22: 1140-1155.
- POULSEN HE, TAYLOR CW, SOBIN LH. Histological typing of female genital tract tumors. Publication no. 13. Geneva: World Health Organization, 1975.
- DISSANAYAKE RVP, SALM R. Sweat-gland carcinomas: prognosis related to histological type. Histopathology 1980; 4: 445-466.
- GALLAGER HS, MILLER GV, GRAMPA G. Primary mucoepidermoid carcinoma of the skin: report of a case. Cancer 1959; 12: 286-288.
- HATTORI H. Goblet cell predominant high-grade mucoepidermoid carcinoma of the index finger. Br J Dermatol 2003; 149: 1091-1092.
- NOURI K, TRENT JT, LOWELL B, VAITLA R, JIMENEZ GP. Mucoepidermoid carcinoma (adenosquamous carcinoma) treated with Mohs micrographic surgery. Int J Dermatol 2003; 42: 957-959.
- 16) RIEDLINGER WF, HURLEY MY, DEHNER LP, LIND AC. Mucoepidermoid carcinoma of the skin: a distinct entity from adenosquamous carcinoma: a case study with a review of the literature. Am J Surg Pathol 2005; 29: 131-135.
- 17) BERK DR, LENNERZ JK, BAYLISS SJ, LIND A, WHITE FV, KANE AA. Mucoepidermoid carcinoma on the scalp of a child. Pediatr Dermatol 2007; 24: 452-453.
- WENIG BL, SCIUBBA JJ, GOODMAN RS, PLATT N. Primary cutaneous mucoepidermoid carcinoma of the anterior neck. Laryngoscope 1983; 93: 464-467.
- LANDMAN G, FARMER ER. Primary cutaneous mucoepidermoid carcinoma: report of a case. J Cutan Pathol 1991; 18: 56-59.
- FERNÁNDEZ-FIGUERAS MT, FUENTE MJ, BIELSA I, FERRÁN-DIZ C. Low-grade mucoepidermoid carcinoma on the vermilion border of the lip. Am J Dermatopathol 1997; 19: 197-201.
- REVERCOMB CH, REITMEYER WJ, PULITZER DR. Clear cell variant of mucoepidermoid carcinoma of the skin. J Am Acad Dermatol 1993; 29: 642-644.
- ZAK FG, PALLADINO VS. Muciparous metaplasia and primary mucoepidermoid skin tumors. Arch Dermatol 1969; 100: 23-25.

- DIWAN AH, SMITH KJ, BROWN R, SKELTON HG. Mucoepidermoid carcinoma arising within nevus sebaceous of Jadassohn. J Cutan Pathol 2003; 30: 652-655.
- 24) IVAN D, HAFEEZ DIWAN A, PRIETO VG. Expression of p63 in primary cutaneous adnexal neoplasms and adenocarcinoma metastatic to the skin. Mod Pathol 2005; 18: 137-142.
- 25) IVAN D, NASH JW, PRIETO VG, CALONJE E, LYLE S, DI-WAN AH, LAZAR AJ. Use of p63 expression in distinguishing primary and metastatic cutaneous adnexal neoplasms from metastatic adenocarcinoma to skin. J Cutan Pathol 2007; 34: 474-480.
- 26) YEN A, SANCHEZ RL, FEARNEYHOUGH P, TSCHEN J, WAG-NER RF JR. Mucoepidermoid carcinoma with cutaneous presentation. J Am Acad Dermatol 1997; 37: 340-342.
- 27) AZORÍN D, LÓPEZ-RÍOS F, BALLESTÍN C, BARRIENTOS N, RODRÍGUEZ-PERALTO JL. Primary cutaneous adenosquamous carcinoma: a case report and review of the literature. J Cutan Pathol 2001; 28: 542-545.
- BANKS ER, COOPER PH. Adenosquamous carcinoma of the skin: a report of 10 cases. J Cutan athol 1991; 18: 227-234.
- 29) FARLEY JH, HICKEY KW, CARLSON JW, ROSE GS, KOST ER, HARRISON TA. Adenosquamous histology predicts a poor outcome for patients with advancedstage, but not earlystage, cervical carcinoma. Cancer 2003; 97: 2196-2202.
- 30) GERUGHTY RM, HENNIGAR GR, BROWN FM. Adenosquamous carcinoma of the nasal, oral and laryngeal cavities: a clinicopathologic survey of ten cases. Cancer 1968; 22: 1140-1155.
- 31) BRANDWEIN MS, IVANOV K, WALLACE DI, HILLE JJ, WANG B, FAHMY A, BODIAN C, URKEN ML, GNEPP DR,

HUVOS A, LUMERMAN H, MILLS SE. Mucoepidermoid carcinoma: a clinicopathologic study of 80 patients with special reference to histological grading. Am J Surg Pathol 2001; 25: 835-845.

- 32) CUBILLA AL, AYALA MT, BARRETO JE, BELLASAI JG, NÖEL JC. Surface adenosquamous carcinoma of the penis. Am J Surg Pathol 1996; 20: 156-160.
- 33) STEWART RW, FOOTE RW, BECKER WF. Mucoepidermoid tumors of salivary glands, Ann Surg 1945; 122: 820-844.
- The World Health Organization histological typing of lung tumors. Am J Clin Pathol 1982; 77: 123-136.
- 35) FOOTE RW, FRAZELL EL. Tumors of the major salivary glands: atlas of tumor pathology. Washington, DC: Armed Forces Institute of Pathology, 1954: sect 4, fasc 11.
- 36) SUÁREZ-PEÑARANDA JM, VIEITES B, VALEIRAS E, VARELA-DURAN J. Primary mucoepidermoid carcinoma of the skin expressing p63. Am J Dermatopathol 2010; 32: 61-64.
- METCALF JS, MAIZE JC, SHAW EB. Bronchial mucoepidermoid carcinoma metastatic to skin. Report of a case and review of the literature. Cancer 1986; 58: 2556-2559.
- WEIDER N, FOUCAR E. Adenosquamous carcinoma of the skin: an aggressive mucin- and gland-forming squamous carcinoma. Arch Dermatol 1985; 121: 775-779.
- 39) JOHNSON DS, SOLOMON AR, WASHINGTON CV. Mucoepidermoid/adenosquamous carcinoma of the skin: presentation of two cases. Dermatol Surg 2001; 27: 1046-1048.
- 40) LÓPEZ V, RUBIO M, SANTONJA N, JORDÁ E. Primary cutaneous mucoepidermoid carcinoma. Am J Dermatopathol 2010; 32: 618-620.