Radial head prosthesis disassembly: case report and medico-legal implications

G. BASILE¹, S. ZAAMI², A. GIORGETTI³, M. BASILE⁴, R. ACCETTA¹, L. BIANCO PREVOT¹, S. FOZZATO¹

¹IRCCS Orthopaedic Institute Galeazzi, Milan, Italy

²Department of Anatomical, Histological, Forensic and Orthopedic Sciences, "Sapienza" University of Rome, Rome, Italy

³Department of Medical and Surgical Sciences, Section of Legal Medicine, University of Bologna, Bologna, Italy

⁴Department of Human and Pediatric Pathology "Gaetano Barresi", University of Messina, Messina, Italy

L. Bianco Prevot and S. Fozzato contributed equally to this work

Abstract. – BACKGROUND: The aim of the treatment of radial head comminuted fractures is the restoration of anatomical normalcy to avoid the risk of several complications such as joint instability.

Among the options for the treatment of such fractures, it is worth mentioning osteosynthesis, resection of the radial head or prosthetic replacement.

In the presence of comminution or severe dislocation of the fracture's fragments, as in our patient's type III Mason fracture, prosthesis implantation is the treatment of choice.

CASE REPORT: This clinical case reports a 22-year-old volleyball player, who during training suffered a comminuted fracture of the radial head, type III according to Mason's classification. A prosthesis was implanted. The post-operative course took place regularly. However, approximately three months after surgery, the patient experienced sudden pain and functional limitation following a normal elbow extension movement, so much so that he required medical attention in our emergency room. Following all the appropriate clinical-instrumental tests, a complete dissociation of the bipolar prosthesis of the radial head was found.

CONCLUSIONS: Our clinical case shows the disassembly of a bipolar radial head prosthesis, a rather rare complication. From a medicolegal perspective, the patients should be aware of the increased risk of requiring further surgery after radial head replacement. When patients are thoroughly informed, they can cooperate and comply with indications more effectively, thus taking an active role in recovery management.

Key Words:

Introduction

Comminuted fractures of the radial head pose a considerable challenge for the orthopedic surgeon, particularly if they occur in young patients. In the past, excision and removal of the radial head was recommended, but patients presented frequent complications such as valgus instability of the elbow¹. To date, however, osteosynthesis treatments with free screws or dedicated plates have been proposed, and if reduction and synthesis of the fracture is not possible, the recommended treatment is the prosthetic replacement of the radial head with a dedicated prosthesis. Different models of prostheses are currently available in terms of materials, silicone or metal, and different modularity, monopolar or bipolar. However, the implantation of a capital prosthesis has been associated with several complications such as joint stiffness, persistent pain, infections, the appearance of heterotopic calcifications, loosening of the prosthetic components with consequent functional reduction of the affected elbow and limitation in normal daily activities². From the standpoint of medicolegal examination, it is important to be able to distinguish complications from errors. Cases have been reported in which the disassembly of a bipolar prosthesis of the radial head has occurred even without any traumatic events. We report here the clinical case of a young patient who suffered the complete disassembly of the bipolar radial head prosthesis. Possible medicolegal implications have also been accounted for.

Radial head fractures, Radial head prosthesis, Radial head replacement, Elbow stiffness, Malpractice, Medicolegal implications.

Case Report

In January 2022, a 22-year-old male patient reported a fall impacting the left hand with the forearm extended during a volleyball game. The patient was admitted to the emergency room of the I.R.C.C.S. Galeazzi Hospital - S. Ambrogio (Milan, Italy), where he immediately underwent clinical and instrumental tests. The radiography of the elbow, performed in two projections (antero-posterior and lateral-lateral), and CT exam documented the presence of a comminuted fracture of the radial head, i.e., type III according to Mason's classification (Figure 1A, Figure 1B).

The patient was then hospitalized. Two days after the traumatic event, the patient underwent prosthetic replacement of the radial head. The operation was performed under local regional anesthesia, using a nerve block of the brachial plexus, with the patient in a supine position, arm abducted on a special support and tourniquet at the root of the affected limb. The humeroradial joint was accessed through the surgical Kocher approach. With a special oscillating saw, an osteotomy was performed to regularize the neck of the radius, after removing and preserving the bone fragments of the head. Subsequently, we continued with the preparation of the medullary canal using dedicated rasps of increasing diameter until a good fit with the rasp was obtained. We proceeded with the implantation of the definitive radial stem with hydroxyapatite coating and therefore not cemented.

To measure the diameter of the fractured radial head, all the removed fragments were reunited and recomposed with a special measuring device. Through the use of test components, attached to the definitive prosthetic stem, the stability and rigidity of the new joint was evaluated intra-operatively until an optimal result was obtained without impingement. We then proceeded with the implantation of the definitive components of the prosthesis to reconstruct the radial humerus joint. An ANTEA A-EXTREMITY® Adler Ortho SpA (Milan, Italy) prosthesis was implanted, in particular a Ti6Al4V PE radial head with a diameter of 23.5 mm, a TiNbN-coated connector collar with an offset of 2.5 mm, a size 3 radial stem. At the end of the implantation of the definitive components, the new elbow joint appeared stable to flexion-extension, pronation-supination movements and varus-valgus stress, with a complete range of motion (ROM), without sensation of joint jerks or impingement.

In the post-operative control radiographs, correct positioning of the prosthetic components and the absence of free joint fragments were observed (Figure 2).

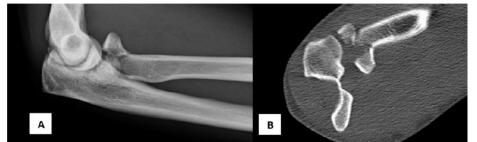

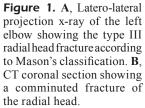

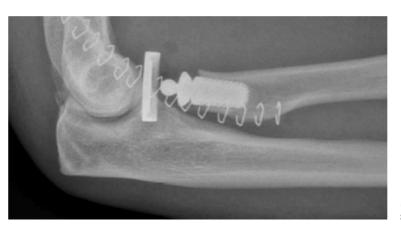

Figure 2. Lateral x-ray of the left elbow showing correct positioning of the prosthesis.

264

The patient was then protected for 2 weeks with a hemi-elbow cast at 90° of flexion, in neutral prono-supination. At the clinical check-up at 15 days of follow-up (FU), the hemi-elbow brace was removed, with the indication to perform passive mobilization of the elbow for the following 7 days and subsequently to start with active assisted mobilization for the gradual recovery of the elbow. Elbow ROM, until subsequent FU at 30 days post-op.

At the FU 1 month after surgery, the patient presented good range of motion with an active extension deficit of 5°, which could be reducible passively and complete pronation-supination. The radiographic examination, performed at the same time, demonstrated adequate positioning of the prosthetic components.

About three months after the operation, however, the patient experienced sudden pain and functional limitation in the left elbow following a normal elbow extension movement. The radiological study performed in emergency showed a complete dissociation of the bipolar prosthesis of the radial head (Figure 3A and 3B).

The patient was admitted to the trauma division and the prosthesis was removed, with the radial stem left in place as it was already osteointegrated, and therefore impossible to mobilize without invasive maneuvers on the radius (Figure 4).

The removed prosthetic components, head and collar, did not show any wear or macroscopic damage to the polyethylene. The capitulum humeri showed no signs of damage on the articular surface. The patient was then protected with a soft bandage for seven days and was allowed to move the elbow freely after stitches removal 15 days after surgery. To continuously follow the healing process, the patient was monitored through our Institute's telemedicine service³. At the clinical follow-up 3 months after the second operation, the patient presented an extension deficit of 20°, a flexion deficit of 30° and approximately 10° deficit in elbow pronation. However, he reported a resumption of normal daily activities with no functional limitations at all.

Discussion

Radial head fractures (RHF) account for nearly 33% of elbow fractures and 4% of all fractures⁴.

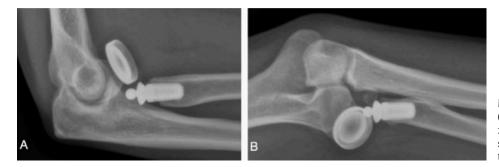

Figure 3. Lateral x-ray (A) and antero-posterior x-ray (B) of the left elbow showing the dislocation of the prosthetic components.

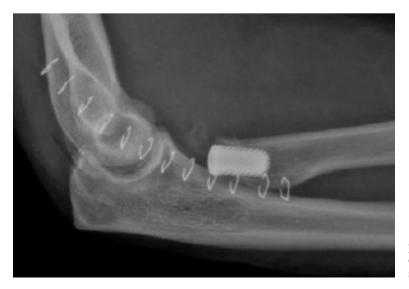

Figure 4. Lateral x-ray of the left elbow: post-operative check-up showing the removal of the head of the prosthesis, while the radial stem was left in place, as it was osseointegrated.

Radial head resection as a treatment for radial head fractures has reported poor functional outcomes. Therefore, fracture fixation when possible or radial head replacement in case of non-synthesisable fractures have been recommended as first-line treatment options^{5,6}. Different types of prostheses have been proposed since the early 1940s. In 1968, Swanson presented a silicone rubber implant that initially gave good results⁷. However, long-term follow-up and biomechanical studies have shown this type of implant to be unsuitable for radial head replacement⁸. Metal prostheses provide better stability to the elbow joint and are well tolerated even in the long term. Various complications can occur in relation to the implantation of radial head prostheses, including joint stiffness and overstuffing, disassembly of the prosthetic components, erosion of the capitulum humeri, elbow instability, infections, neuro-vascular lesions9. In this regard, complications may occur related to inadequate surgical technique and inappropriate choice of implant¹⁰. From a medicolegal point of view, it is essential to know how to distinguish complications from errors¹¹. The complication is the inadvertent, unforeseeable and unpreventable, and sometimes not entirely controllable, "consequence" of a medical-surgical technical activity. The error is the "consequence" of a medical-surgical technical activity that is inadequate or incompatible with the mandatory assumptions characterizing professional conduct. Management of acute nonreconstructible radial head fractures in unstable elbow injuries with radial head replacement has a high risk of reoperation. Patients should be informed about this risk of secondary intervention, which appears to peak within 1 year of implantation¹². For this reason, it is advisable to pay particular attention to the planning of the therapeutic protocol, after an adequate information process and direct involvement of the patient, who must be aware of the possible risks and complications related to the procedure^{13,14}.

However, the radial head prosthesis remains a suitable option for fractures of the radial head that cannot be reduced or synthesized or in cases of malunion with secondary arthritis in the outcomes of conservative or surgical treatment of fractures¹⁵. Adequate neck resection and accurate sizing of the radial head implant constitute two of the main success-conducive factors. Patients, particularly younger ones, should be informed about the increased risk of requiring further surgery after radial head replacement¹⁶. When patients are adequately

informed, they are then able to cooperate more effectively and take an active role in the healing process¹⁷. The timing of communication between doctor and patient constitutes treatment time¹⁸ and enables each patient to make a pondered decision on whether or not to adhere to a specific treatment. It is therefore essential in the informed consent process in order to guarantee full decision-making autonomy. Such an awareness-based process entails the consolidation of a correct preliminary information phase as an essential requirement¹⁹.

The clinical case analyzed herein shows the disassembly of an ANTEA A-EXTREMITY® bipolar radial head prosthesis from Adler Ortho SpA (Milan, Italy). This complication is a rare event in radial head prostheses, but well described in other districts, such as in bipolar hip prostheses²⁰. Although the advantages of bipolar radial head implantation are evident, it does expose the implant to the risks of dislocation and disengagement²¹. In fact, disassembly of the radial head was found only in patients who had received bipolar prostheses, which points to a clear correlation between the inclination angle of the radial head and radiocapitellar subluxation²². Unlike the monopolar metal head, which behaves in a similar way to the native radial head, the resistance to radiocapitellar subluxation is somewhat more vulnerable for the bipolar head, due to its higher degree of inclination favoring subluxation²³.

Disassembly of the bipolar radial head prosthesis is a complication often related to persistent posterolateral instability. Herald et al²⁴, for example, argue that the cause of disassembly may lie in elbow instability. The bipolar head can become engaged under the capitulum humeri, leading to an impingement that favors the disconnection between the prosthetic head and the connector collar. Therapeutic management relies on bloody reduction through the same skin incision used for the first implant. The two possible options are: repositioning of the radial head prosthesis after replacing the disassembled components or its elimination. At the same time, the reinsertion or re-tensioning of the lateral collateral ligament complex will be an option, in the event that a postero-lateral instability is found during the revision surgery, which was not at the time of the first surgery²⁵. The disassembly of the prosthetic components can also be favored by prosthesis-loosening or overstuffing. Should surgery be unsuccessful, a viable option may be revision using a prosthesis of the radial head, with the inclusion of a long stem and its alignment to the axis of rotation of the forearm. Such event does however entail well-known intrinsic difficulties linked to revision surgery, mostly determined by the reduction of the bone stock and the breakdown of the soft tissue envelope²⁶.

Conclusions

In conclusion, it is worth noting that the treatment of comminuted radial head fractures entails major complexities. The treatment of choice is generally reduction and synthesis of the fracture. When synthesis is not possible, the implantation of a capital prosthesis may be a valuable alternative. The disassembly of the bipolar radial head prosthesis is a rare but possible event. When it occurs early, surgical intervention is needed to minimize the damage caused by the prosthetic components at the articular cartilage level of the capitulum humeri and the ulnar radial pit.

Authors' Contributions

Conceptualization, G.B., L.B.P and S.F.; methodology, G.B., S.F., R.A., L.B.P.; validation, G.B., S.F., M.B., R.A., S.Z., M.L. and L.B.P; investigation, G.B., S.F., L.B.P and R.A.; data curation, G.B., S.F. and S.Z.; writing—original draft preparation, S.F., G.B., M.L., S.Z. and L.B.P.; writing—review and editing, G.B., S.F. and S.Z.; visualization, G.B., S.F., M.B. and R.A.; supervision, G.B., S.Z. and S.F.. All authors have read and agreed to the published version of the manuscript.

Conflict of Interest

The authors declare that they have no conflict of interest.

Ethics Approval

This study did not require the approval of the ethics committee and did not entail any damage to the rights, safety, and health of the people involved. This study has pursued as its primary objective, above all others, the well-being of the patient involved.

Informed Consent

The informed consent to participate in the study was obtained from the patient, along with his agreement to publish all the necessary information and data.

Funding

This research received no external funding.

Data Availability

The data presented in this case report are available on request from the corresponding author.

CARE Checklist Statement

The manuscript was prepared and revised according to the CARE Checklist (2016).

ORCID ID

- G. Basile: 0000-0001-9602-4223
- S. Fozzato: 0000-0002-6368-2614
- L. Bianco Prevot: 0000-0002-9093-630
- R. Accetta: 0009-0002-7924-4405
- M. Basile: 0009-0004-5156-8744
- S. Zaami: 0000-0001-5741-7139
- A. Giorgetti: 0000-0002-0441-9787.

References

- Beingessner DM, Dunning CE, Gordon KD, Johnson JA, King GJ. The effect of radial head excision and arthroplasty on elbow kinematics and stability. J Bone Joint Surg Am 2004; 86: 1730-1739.
- Delclaux S, Lebon J, Faraud A, Toulemonde J, Bonnevialle N, Coulet B, Mansat P. Complications of radial head prostheses. Int Orthop 2015; 39: 907-913.
- Basile G, Accetta R, Marinelli S, D'Ambrosi R, Petrucci QA, Giorgetti A, Nuara A, Zaami S, Fozzato S. Traumatology: adoption of the Sm@rtEven application for remote evaluation of patients and possible medico-legal implications. JCM 2022; 23: 3644.
- Duckworth AD, Clement ND, Jenkins PJ, Aitken SA, Court-Brown CM, McQueen MM. The epidemiology of radial head and neck fractures. J Hand Surg Am 2012 37: 112-119.
- Pike JM, Athwal GS, Faber KJ, King GJ. Radial head fractures - an update. J Hand Surg Am 2009; 43: 557-565.
- Swensen SJ, Tyagi V, Uquillas C, Shakked RJ, Yoon RS, Liporace FA. Maximizing outcomes in the treatment of radial head fractures. J Orthop Traumatol 2019; 20: 15-16.
- Obert L, Lepage D, Huot D, Givry F, Clappaz P, Garbuio P, Tropet Y. Unreconstructible radial head fracture: resection, implant of Swanson or prosthesis? Retrospective comparative study. Chir Main 2005; 24: 17-23.
- King GJW, Zarzour Z, Rath D, Dunning C, Patterson S, Johnson J. Metallic radial head arthroplasty improves valgus stability of the elbow. Clin Orthop 1999; 368: 114-125.
- Georgiou G, Siapkara A, Dimitrakopoulou A, Provelengios S, Dounis E. Dissociation of bipolar hemiarthroplasty of the hip after dislocation. A report of five different cases and review of literature. Injury 2006; 37: 162-168.
- Munoz-Mahamud E, Fernández-Valencia JA. Acute disassembly of a bipolar radial head arthroplasty. Orthop Traumatol Surg Res 2010; 96: 702-705.
- Basile G, Fozzato S, Bianco Prevot L, Accetta R, Ciccarelli A, Familiari F, Zaami S. Monteggia fracture type Bado I associated with ipsilateral

fracture of distal humerus with posterior interosseous nerve palsy: medico-legal implications and methodological analysis of the evaluation. Eur Rev Med Pharmacol Sci 2023; 27: 5614-5619.

- 12) Cristofaro CD, Carter TH, Wickramasinghe NR, McQueen MM, White TO, Duckworth AD. High Risk of Further Surgery After Radial Head Replacement for Unstable Fractures: Longer-term Outcomes at a Minimum Follow-up of 8 Years. Clin Orthop Relat Res 2019; 477: 2531-2540.
- 13) Basile G, Avato FM, Passeri A, Accetta R, Amadei F, Giorgetti A, Castoldi D, Fozzato S. Atrophic pseudarthrosis of humeral diaphyseal fractures: medico-legal implications and methodological analysis of the evaluation. Acta Biomed 2022; 1: 93-96.
- Marcelino Gomes LS, do Carmo W, de Souza W. Femoral stem dislodgement during bipolar hemiarthroplasty dislocation. Orthopedics 2011; 34: 203.
- Carità E, Donadelli A, Cugola L, Perazzini P. Radial head prosthesis: results overview. Musculoskelet Surg 2017; 101: 197-204.
- 16) Duckworth AD, Wickramasinghe NR, Clement ND, Court-Brown CM, McQueen MM. Radial head replacement for acute complex fractures: what are the rate and risks factors for revision or removal?. Clin Orthop Relat Res 2014; 472: 2136-2143.
- Jildeh TR, Abbas MJ, Hengy MH, O'Brien H, Gani GS, Okoroha KR. Informed Consent for the Orthopaedic Surgeon. JBJS Rev 2021; 9: e21.00018.
- Legge 8 marzo 2017, n. 24 "Disposizioni in materia di sicurezza delle cure e della persona assistita,

nonché in materia di responsabilità professionale degli esercenti le professioni sanitarie". Italy, 2017. Available at: https://www.gazzettaufficiale. it/eli/id/2017/03/17/17G00041/sg.

- Montanari Vergallo G, Zaami S. Guidelines and best practices: remarks on the Gelli-Bianco law. Clin Ter 2018; 169: 82-85.
- 20) Coleman SH, Bansal M, Cornell CN, Sculco TP. Failure of bipolar hemiarthroplasty: a retrospective review of 31 consecutive bipolar prostheses converted to total hip arthroplasty. Am J Orthop 2001; 30: 313-319.
- Herald J, O'Driscoll S. Complete dissociation of a bipolar radial head prosthesis: A case report. J Shoulder Elbow Surg 2008; 17: 22-23.
- 22) Moon JG, Kim JH, Jung YJ, Lim MJ, Lee HD. Relationship between the tilt angle of bipolar radial head prostheses and radiological radiocapitellar instability. Acta Orthop Traumatol Turc 2020; 54: 372-377.
- 23) Moon JG, Berglund LJ, Zachary D, An KN, O'Driscoll SW. Radiocapitellar joint stability with bipolar versus monopolar radial head prostheses. J Shoulder Elbow Surg 2009; 18: 779-784.
- Herald J, O'Driscoll S. Complete dissociation of a bipolar radial head prosthesis: a case report. J Shoulder Elbow Surg 2008; 17: 22-23.
- Delclaux S, Lebon J, Faraud A, Toulemonde J, Bonnevialle N, Coulet B, Mansat P. Complications of radial head prostheses. Int Orthop 2015; 5: 907-913.
- 26) Heifner JJ, Kolovich GP, Bolano LE, Sibley PA, Gonzalez GA, Mercer DM. Revision of Failed Radial Head Arthroplasty. Hand 2023; 8: 15-20.